REVIEW ARTICLE



Proactive Management for Gastric, Colorectal and Appendiceal Malignancies: Preventing Peritoneal Metastases with Hyperthermic Intraperitoneal Chemotherapy (HIPEC)

Paolo Sammartino¹ · Daniele Biacchi¹ · Tommaso Cornali¹ · Maurizio Cardi¹ · Fabio Accarpio¹ · Alessio Impagnatiello¹ · Bianca Maria Sollazzo¹ · Angelo Di Giorgio¹

Received: 15 October 2015 / Accepted: 20 January 2016 / Published online: 26 January 2016 © Indian Association of Surgical Oncology 2016

Abstract An integrated treatment strategy using peritonectomy procedures plus hyperthermic intraperitoneal chemotherapy (HIPEC) is now a clinical standard of care in selected patients with peritoneal metastases and primary peritoneal tumors. This comprehensive approach can offer many patients, who hitherto had no hope of cure, a good quality of life and survival despite limited morbidity. The increasingly successful results and chance of interfering in the natural history of disease has prompted research to develop for some clinical conditions a therapeutic strategy designed to prevent malignant peritoneal dissemination before it becomes clinically evident and treat it microscopically (tertiary prevention). The main factor governing successful cytoreductive surgery and predicting outcome is the extent of peritoneal spread assessed with the peritoneal cancer index (PCI). In peritoneal metastases from colorectal and gastric cancer the PCI score acquires a specific role acting as the cut-off between patients who can undergo curative surgery or palliation. Long-term results show that the only group enjoying favorable results are patients with limited disease (a statistical minority). By applying to appropriately selected patients with primary malignancies a proactive management strategy including HIPEC we can treat patients with microscopic peritoneal dissemination and therefore at PCI 0. Among treated conditions pseudomyxoma peritonei enjoys the best results. But a major future advance comes from identifying among lesions at major risk of pseudomyxoma.

Keywords Peritoneal metastases · Proactive management · Gastric cancer · Colorectal cancer · Appendiceal cancer

Until the 1980s consensus considered endoperitoneal spread from an intraabdominal neoplasm and a primary tumor developing within the peritoneum conditions for which no therapy existed apart from palliative procedures able to guarantee only a few months of life [1]. Thanks to Paul Sugarbaker's pioneering efforts [2, 3], advances over the past 30 years now offer these patients a standardized integrated (multimodal therapy) combining cytoreductive surgery (CRS) (peritonectomy procedures) with hyperthermic intraperitoneal chemotherapy (HIPEC), an approach that has in selected cases allowed hitherto unhoped for survival [4-8]. Owing to these results the previously used term carcinomatosis, which implies a terminal condition, has been abandoned and cancer spread into the peritoneal space is now referred to as peritoneal metastases, a term that more intuitively implies a chance for cure similar to that for disease in other currently treatable localizations, such as hepatic and lung metastases [9]. At the 9th International Congress on Peritoneal Surface Malignancies the Peritoneal Surface Oncology Group International (PSOGI) guidelines recommend CRS combined with HIPEC as the preferred treatment for pseudomyxoma peritonei, for appendiceal neoplasia with peritoneal metastases and for selected patients with peritoneal mesothelioma or peritoneal metastases with moderate spread from colorectal cancer. Although this strategy may be helpful also in patients who have ovarian or advanced peritoneal metastases from gastric cancer, additional evidence is needed from ongoing collaborative studies at experienced treatment centers [10]. Collectively the literature to date suggests that the currently generalized use of proper selection criteria, advanced surgical techniques and lack of substantially new drugs in the pipeline argue, at least in the short term, against a further improvement

Paolo Sammartino paolo.sammartino@uniroma1.it

¹ Department of Surgery P. Valdoni, University of Rome "Sapienza", Viale del Policlinico 155, 00186 Rome, Italy

in the results for the aforementioned peritoneal dissemination or in the available therapeutic strategies. For this reason, research in this field seems now to move in two different directions. The first consists in using these integrated procedures to treat peritoneal spread from cancers hitherto left untreated (breast, small bowel, and endometrial cancer) [11–13].

The second research direction, on which this review focuses, concerns developing proactive management for peritoneal metastases for specific primary malignancies (gastric, colorectal and appendiceal tumors). Consensus opinion among those who treat these diseases affirms that the good results obtained with integrated treatment (CRS + HIPEC) for peritoneal metastases from gastric and colorectal cancer correlate closely with the extent of peritoneal spread. The higher the peritoneal cancer index (PCI) [14] the less likely are we to achieve a good therapeutic outcome and acceptable long-term results. In these cases, the amount of peritoneal spread negatively influences the patient's outcome to such an extent that the PCI score seems to acquire a specific role as a cut-off value for selecting candidates for CRS plus HIPEC [7, 15-18]. Ample evidence shows that in these patients whether we can intervene to interrupt a frequently unfortunate clinical history depends exclusively on applying the same therapeutic procedures used to treat peritoneal spread but intervening at an earlier time-point, when peritoneal spread remains microscopic (tertiary prevention). The preventive approach originated from the concept originally expressed by Benjamin Franklin "An ounce of prevention is worth a pound of cure" and later underlined by Paul Sugarbaker in a well-known article that expresses the underlying therapeutic rationale right from the title "It's what the surgeon does not see that kills the patient" [19]. Analogously, though in another clinical setting, others adapted the concepts for "proactive management" to treat appendiceal neoplasms in preventing pseudomyxoma peritonei (PMP). PMP is a clinical condition caused by mucin accumulating within the peritoneum secondary to mucinous epithelial neoplasia. Mucinous neoplastic epithelium most often spreads to the peritoneum from a low-grade appendiceal mucinous neoplasm (LAMN) or mucinous adenocarcinoma [20]. In about 20 % of the patients with a mucinous tumor in the appendix PMP subsequently develops. Even though multimodal treatment (CRS + HIPEC) for peritoneal metastases obtains its best results in PMP, several investigators in recent years suggest that using proactive management on a presumably initial lesion such as an appendiceal mucinous neoplasm tumor could prevent PMP from developing [21, 22].

Proactive Management for Peritoneal Metastases from Gastric Cancer

An estimated 951,600 new gastric cancer cases and 723,100 deaths occurred in 2012 worldwide. Even though the

incidence of gastric cancer has steadily declined in the more developed countries in Northern America and Europe since the mid-20th century, these data suggest that treatment results remain disappointing [23]. From 5 to 20 % of patients already have peritoneal metastases at diagnosis and metachronous peritoneal metastases onset during a 5-year follow-up in a percentage ranging from 29 to 38 % of the patients who underwent resection with curative intent [24-26]. Even though the past 10 years have witnessed advances in systemic chemotherapy and novel targeted drugs, no phase III study has vet proved that any therapeutic regimen has really benefitted disease progression [27]. As in other clinical conditions characterized by peritoneal metastases, our literature review identified several studies reporting the results obtained with CRS + HIPEC (usually always preceded by systemic or endoperitoneal neoadjuvant chemotherapy or both) in gastric cancer [6, 18, 28, 29] (Table 1). Among these, the study conducted by Yang et al. [6] - one of the few randomized control studies focusing on cytoreductive surgery for peritoneal metastases - has shown that in patients with peritoneal spread from gastric cancer CRS + HIPEC achieves better results than CRS alone.

In general, therefore, outcomes after integrated treatment for peritoneal metastases from gastric cancer, though better than those after systemic chemotherapy alone, remain exceedingly disappointing. Ample data confirm as the main independent factors indicating a worsening prognosis, a PCI >6 and the presence of metachronous peritoneal metastases [6, 18]. These observations clearly support a proactive approach to peritoneal metastases in advanced gastric cancer so as to treat microscopic endoperitoneal spread before it becomes clinically evident. In gastric carcinoma lengthy debate questions whether the various diagnostic techniques can reliably ascertain a positive endoperitoneal cytologic finding, what this means for prognosis and how it influences the therapeutic strategy [30, 31]. A systematic review published in recent years confirms that the various diagnostic techniques have intrinsic limitations related to reliability, to the cost-benefit ratio and last to the time needed to obtain a response able to influence therapeutic strategies [32]. The limitations of the perioperative cytological diagnosis have prompted many, almost exclusively Asian investigators, to conduct numerous studies addressing HIPEC understood as hyperthermic perioperative adjuvant chemotherapy done with curative intent in patients with no signs indicating peritoneal spread but with gastric carcinoma invading the serosa. Three meta-analyses conducted in recent years show that this strategy especially when combined with R0 resection can reduce the onset of peritoneal recurrence more efficiently than standard treatment and improve the outcome without increasing morbidity [33–35]. Although these results remain important even today, perioperative chemotherapy regimens still need standardizing especially given the systemic or endoperitoneal neoadjuvant

 Table 1
 Cytoreduction + HIPEC

 in gastric cancer with peritoneal
 metastases

Results of cytoreduction + HIPEC							
Author/year	n/pts	Morbidity %	Mortality %	Survival			
				Median (mo)	Survival rate %		
Glehen 2010	159	20	6.5	9	23		
Yang 2011	34	14.7	_	11	15		
Canbay 2014*	152	23.6	3.9	15.8	10.7		
Magge 2014	22	52	4.3	9.5	18		

*Bidirectional neoadjuvant chemotherapy prior to surgery

chemotherapy regimens that patients often undergo. Besides, these studies typically conducted in Asian countries receive scarce support from those in Western countries where stomach cancer also owing to its low epidemiological incidence finds it hard to fit into a homogenous therapeutic organization.

Proactive Management of Peritoneal Metastases from Colorectal Cancer

Colorectal cancer is one of the leading causes of cancer death in developed countries. Despite recent advances in understanding the molecular pathogenesis and improvements in diagnosis and treatment, more than 1,2 million new cases and 600,000 deaths occur annually worldwide and cure rates remain low for patients with metastatic or recurrent disease [36]. According to reports from the National Cancer Institute, colon cancer is a highly treatable disease, and when confined to the bowel is often curable. Primary treatment, surgery, results in a cure in about 50 % of the patients. A major problem, however, and often the ultimate cause of death, is recurrence after surgery [37]. Recurrence remains a frequent cause of mortality after the surgical treatment of colorectal cancer with curative intent. Epidemiological studies show that the site involved by recurrent disease (liver, lung, locoregional sites) can vary according to the site of the primary tumor and its stage [38, 39]. Specifically for colorectal cancers a cumulative analysis addressing disease recurrence is made more complex, especially for locoregional recurrence, by the different approaches used in treating rectal tumors and colon tumors. In this scenario, major influential factors are the primary tumor site (colon vs. rectum) and treatment variables. In the past, survival was from 5 % to 10 % higher for colon than for rectal cancer [40, 41]. Over the decades the widespread usage in rectal surgery of total mesorectal excision (TME) procedures popularized by Heald and Ryall [42], together with neoadjuvant chemoradiotherapy protocols in advanced cases, have lowered local recurrence rates and improved survival [43-45]. Similar trends remain unobserved in colon cancer, and patients with colon cancer now have a worse prognosis than those with rectal cancer even though they more frequently undergo adjuvant chemotherapy [46-49]. Cancer statistics in the United States as well as in Europe show that in the past 20 years the survival rates for rectal cancer have overtaken those for colon cancer [50, 51]. Yet the criteria for defining and quantifying endoperitoneal recurrence in colon cancer remain unclear, some proposed classifications that leave the problem unsolved [52] and some investigators surprisingly considered peritoneal seeding or ovarian involvement after colonic resection as distant metastases [53]. If we accept the term "locoregional recurrence" in resected colonic cancer defined in an aspecific way, data from 27,000 patients resected for cure yield a recurrence rate ranging between from 5.6 to 12.8 % of the cases [54-63] (Table 2). Conversely, when published data refer specifically to peritoneal metastases (and in these cases include also those from rectal cancer) the rates for metachronous spread approach the previously cited figures. The rate for metachronous peritoneal spread increases in pT3/pT4 tumors, namely 60-70 % of the patients usually treated in surgical centers. Equally important, metachronous spread rates would be even higher if they referred only to patients with colonic cancer [64-66] (Fig. 1). Strategies for treating locoregional recurrence in colon cancer are disappointing for two reasons: first because only 30 % of patients can be surgically treated and second because from this 30 % only 30 % survive 5 years, leaving only 10 % of patients with a chance of being cured [67]. For the aforementioned reasons, the results of surgical treatment for these patients are difficult to analyze because some papers specifically report the results obtained for socalled locoregional recurrence whereas others refer to cytoreductive surgery (usually combined with intraoperative chemotherapy) for peritoneal metastases insofar as the two clinical conditions usually coexist. Two of the largest series describing attempted salvage surgery for locoregional recurrences from colon cancer reported by the Memorial Sloan Kettering Cancer Center and by the Netherland Cancer

Table 2 Rate of locoregional
recurrence in colon cancer
patients resected for cure

27,111 Colon cancer patients resected for cure					
Study	PTS (N)	Locoregional recurrence (%)			
Manfredi s. (54)	2657	12,8			
Stockholm colorectal cancer study group (55)	1856	11,5			
Color trial (56)	1076	8			
Netherlands cancer registry (57)	2282	6,4			
Classic trial (58)	413	5 LEFT 14,7 RIGHT			
Digestive cancer registry cote d'or (59)	3375	8,2			
German research group oncology of gastrointestinal tumor (60)	904	8,4			
Danish colorectal cancer group (61)	9333	12,2			
Korean national cancer center (62)	1632	4,1 LEFT 8,5 RIGHT			
Japanese society for colorectal cancer (63)	3583	5,6			

Registry [57, 68], showed a Kaplan-Meier 5-year survival rate between 25 and 40 %.

Peritoneal spread from colorectal cancer has long been regarded as a terminal condition carrying a dismal prognosis. Only during the past 10 years has a new approach combining CRS + HIPEC yielded encouraging results [7, 69, 70]. A French multicenter study [7] showed that in the surgical approach to colorectal peritoneal metastases the determinant factor in predicting the likelihood of achieving optimal cytoreduction and a major prognostic indicator is the PCI. When the PCI is low, long-term results and postoperative morbidity improve. The PCI score is a critical issue in evaluating patients to undergo CRS and HIPEC for peritoneal metastases from colorectal cancer. Some suggest that 20 is a limit over which the surgical approach should be excluded [71]. Yet even if the Uppsala group report that treatment for high–volume peritoneal disease (PCI >20) seldom results in long-term

survival [72], in their multivariate analysis Goéré et al. found as the only independent factor predicting cure a PCI of 10 or less (73): the median PCI in long-term survivors was 4, a value we rarely find in our clinical practice.

Among the first to suggest using preventive perioperative intraperitoneal chemotherapy in colorectal cancer were Jayne et al. several years ago [74]. Various investigators have reproposed this strategy particularly in patients with free endoperitoneal cancer cells [75, 76]. In 2014 Sloothaak et al. [77] published a systematic review evaluating the main experiences in preventing endoperitoneal spread in advanced colorectal cancer with proactive endoperitoneal chemotherapy. Unfortunately the various studies evaluated used different selection criteria, drugs and timing for intraperitoneal therapy. Despite these drawbacks, collectively these studies suggest that proactive intraperitoneal chemotherapy (including HIPEC) after primary resection is feasible, well-tolerated

Peritoneal metastases in ed colorectal cancer	PERITONEAL METASTASES IN RESECTED COLORECTAL CANCER					
	STOCKOLM COUNTY COUNCIL REGISTRY 11124 PTS	Synch. Metach. Metach. pT3/pT4	4.3 % 4.9 % 6.2 %			
			Br J Surg 2012			
	EINDHOVEN CANCER REGISTRY					
	18738 PTS	Synch.	4.8 %			
	5671 PTS	Metach. Metach. pT3/pT4	3.4 % 4.5 % EJSO 2014			
	KERSCHER A.G. 9333 PTS	Synch. Metach. Metach. pT3/pT4	4.7 % 3.2 % 7.2 %			

Br J Cancer 2013

INDEPENDENT RISK FACTORS FOR METACHRONOUS PERITONEAL SPREAD ARE: COLON CANCER, pT4 TUMOR, NODES POSITIVE, MUCINOUS ADENOCARCINOMA, AGE < 60 YRS, < 12 NODES EXAMINED

Fig. 1 resecte

and possibly reduces metachronous peritoneal spread. What we now need are data from well-designed randomized control trials addressing two fundamental issues: which patients these trials should include and the optimal timing for HIPEC. Published studies so far focus their efforts in preventing peritoneal metastases in colorectal cancer on second-look surgery plus HIPEC, a strategy proposed by Elias et al. [78]. Based on these preliminary results, a multicenter randomized trial was designed in France in 2010 (Prophylochip) [71] comparing, in asymptomatic patients at high risk of colorectal peritoneal metastases, systematic second-look + HIPEC (oxaliplatin intraperitoneally + intravenous 5-FU) with standard surveillance. Patient accrual for this trial has recently completed (Fig. 2). This trial nevertheless raises questions regarding patient selection because the main study group comprises patients whose malignancies had already spread to the peritoneum at the first operation, hence were incorrectly defined as "patients at risk of peritoneal spread" [79]. A trial more closely addressing the concept of proactive management is the COLOPEC trial started last April in The Netherlands and involving nine Dutch HIPEC centers. The target is patients with colon cancer pT4 any N M0 selected before or after primary surgery with HIPEC (oxaliplatin +5-FU) given simultaneously or eventually delayed in the immediate postoperative period. The trial randomizes 88 patients per arm to receive adjuvant systemic chemotherapy only versus adjuvant HIPEC plus adjuvant systemic chemotherapy. At 18 months staging laparoscopy is done in both treatment arms in patients considered disease-free [80] (Fig. 3). Even though the rationale underlying the decision to limit preventive measures to avoid peritoneal recurrence only to patients with pT4 tumors seems correct, in clinical practice identifying pT4 tumors preoperatively with the current diagnostic tools seems an almost impossible task. Multidetector computed tomography (MDCT) is highly accurate in distinguishing pT1-2 from pT3-4 tumors, but differentiating between pT3 and pT4 tumors remains a challenging task [81-84]. A correct differential diagnosis between pT3 and pT4 tumors is even difficult macroscopically unless tumor filtrates clearly into adjacent organs, and often requires a thorough pathologic assessment [85]. These observations underline that because correctly identifying pT4 tumors preoperatively and perioperatively remains difficult, patients selected for the COLOPEC trial will inevitably undergo a two-stage procedure, primary resection followed by HIPEC. Equally important, pathology studies also showed that, as in lung cancer [86], pT3 tumors invading the peritoneal elastic lamina (30 % of the cases) and pT4 cancers have the same outcome [87-90]. Studies designed to decide on the therapeutic strategy before the definitive pathological assessment are therefore unable to consider pT3 and pT4 tumors separately. For this reason, the FOXTROT trial, aimed to investigate the feasibility, safety and efficacy of preoperative systemic chemotherapy for locally-advanced but operable colon cancer, considered pT3 (with extramural depth > 5 mm) and pT4 tumors together [91]. Based on previous studies conducted in our Institution [92, 93], a new trial (PROMENADE trial) will start next year in four high-volume centers for colon cancer surgery in Italy. The target is patients with pT3, pT4 tumors any N, M0, selected by MDCT (in patients with suspected systemic disease combined with functional positron-emission tomography (PET)), who will be randomized (153 patients in each arm) to undergo standard surgical treatment versus proactive management (standard surgery plus complete greater omentectomy, appendectomy, resection of the round ligament of the liver and, in postmenopausal women, a bilateral adnexectomy) including

Fig. 2 PROPHYLOCHIP trial



PROPHYLOCHIP

- COLORECTAL CANCER PRESENTING AT THE TIME OF PRIMARY RESECTION
- ✓ MINIMAL CARCINOMATOSIS (RESECTED)
- ✓ OVARIAN METASTASES (RESECTED)
- ✓ PERFORATION OF THE PRIMARY TUMOR OR IATROGENIC RUPTURE DURING SURGERY

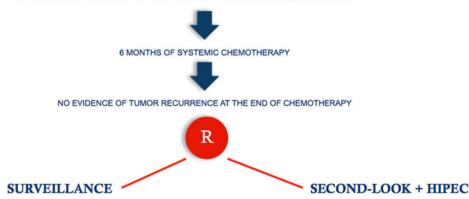

Fig. 3 COLOPEC trial

ADJUVANT HIPEC IN PATIENTS WITH COLON CANCER AT HIGH RISK OF PERITONEAL SPREAD



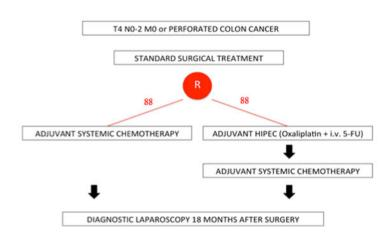

HIPEC (oxaliplatin +5 FU). In both groups adjuvant systemic chemotherapy will be given in patients with pT3 tumors invading the peritoneal elastic lamina, in pT4 tumors and in patients with lymph node metastases (Fig. 4). Even though the COLOPEC and PROMENADE trials have almost the same primary and secondary endpoints (including rate of metachronous peritoneal spread and outcome) other factors in the two trials differ. In the PROMENADE trial we include patients with pT3 tumors and have several reasons for doing so. First consensus experience from surgeons treating peritoneal metastases from colorectal cancer suggests that peritoneal spread correlates with the same rate in pT3 and in pT4 tumors [65, 74, 94]. Second, correctly assessing serosal invasion in colorectal cancer is difficult and can require extensive tissue sampling. The studies conducted by several far eastern authors show that the subserosal elastic lamina is an anatomic

landmark for stratifying pT3 colorectal cancer. When a pT3 tumor invades the subserosal elastic lamina, as it does in 30 % of the cases currently classified as pT3, the clinical outcome almost matches that in patients with pT4 cancer [87–90]. Other differences involve the timing for HIPEC, the decision as to whether to include other surgical procedures and last, including in the trial surgical quality measures. The PROMENADE trial foresees compulsory HIPEC given as soon as the surgical procedure ends whereas COLOPEC because they use it only in patients with pT4 tumors and definitive histopathological findings - often waits for some days after surgery. Another difference is that unlike COLOPEC the PROMENADE trial envisages ancillary surgical procedures such as omentectomy and adnexectomy. The COLOPEC investigators [80] underline that no evidence exists to justify these procedures especially in patients who

Fig. 4 PROMENADE trial

ADJUVANT HIPEC IN PATIENTS WITH COLON CANCER AT HIGH RISK OF PERITONEAL SPREAD

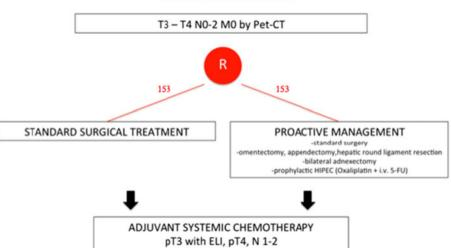

PROMENADE TRIAL

undergo HIPEC, a procedure explicitly aimed to eradicate microscopic residual disease. Even though we might agree that no clinical evidence exists for justifying these ancillary resections we underline that removing these anatomic structures known at high risk of harboring tumor cells (omentum or appendix) is included in the guidelines for staging initial ovarian cancers [95]. Hence these procedures might seem reasonable in patients presenting with a large colon tumor infiltrating the peritoneal serosa despite HIPEC. Last, in designing study protocols for preventing locoregional or diffuse peritoneal recurrence our experience suggests that we need to establish criteria for surgical quality intended to leave uninfluenced the meaning of the awaited results. For this reason, we consider that the PROMENADE trial should include only patients resected with curative intent and whose surgical specimen contains, according to the criteria stated by the American Joint Committee on Cancer Staging (7th edition), a congruent lymph node count established in our protocol as a minimum number of 12 [96, 97].

Proactive Management of Peritoneal Metastases from Appendiceal Tumors

PMP has an estimated incidence of 1-2 in a million [98] and is listed by the National Organization for Rare Disorders as a rare disease [99]. Appendiceal mucinous neoplasms are considered equally rare tumors with an age-adjusted incidence of 0-12 cases per 1 million individuals per year [100]. As many as 50 % of these patients present with mucinous ascites. The main clinical and pathological prognostic factors for PMP developing are stage at diagnosis and pathologic features of primary tumor [101]. Data from the National Cancer Institute's Surveillance Epidemiology and End Results (SEER) showed that the overall incidence of PMP and disease diagnosis in younger patients increased and survival improved from 1973 to 2006 mainly because patients with appendiceal mucinous tumors with advanced stage disease underwent CRS + HIPEC [102]. The finding that three-quarters of the patients with appendiceal mucinous tumors presented with symptoms of acute appendicitis or right iliac fossa pain suggests that many attend general surgical services. Hence at least at disease onset most of these patients are managed by non-specialist centers who lack the necessary know-how and technical equipment needed for CRS + HIPEC. And notwithstanding an interesting contribution showing that among patients who present to a general hospital with symptoms of acute appendicitis, criteria exist that raise a suspicion of appendiceal cancer (patient's age, disease onset with perforation) [103], most cases are diagnosed only after anatomopathological operative specimen analysis. Hence the onset of PMP can be preventively managed only as second-look surgery [22]. Of great interest in this regard is the study conducted by McDonald et al. at Manchester University, UK, who reviewed patients who had a LAMN and disease limited to the appendix or immediate peri-appendiceal tissues, and identified two LAMN subtypes, LAMN I (disease confined to the appendiceal lumen) and LAMN II (mucin or neoplastic epithelium or both in the appendiceal submucosa, wall or periappendiceal tissue or both, with or without perforation) that differed in pathological features and risk for dissemination towards PMP [21]. Patients with LAMN II lesions are therefore at increased risk for dissemination and even those with no clinical signs of spread should undergo second-look with preventive HIPEC. In their series, second-look disclosed mucin in the peritoneum or microscopic spread in 47 % of the patients [21]. Identifying a LAMN class at risk therefore opens the way to minimal access laparoscopic CRS combined with HIPEC [104].

Closing Remarks

The idea of preventing peritoneal metastases before they arise is now among the most interesting though speculative concepts in this fascinating oncologic surgical field. Tertiary prevention, to which proactive management is inter-connected, is ideally suited to advanced colorectal and gastric M0 tumors for which the treatment of metachronous peritoneal spread fails to achieve satisfactory results. In these patients, the ideal therapeutic aim is to treat microscopic peritoneal spread (PCI = 0), a clinical condition that is probably frequently present in patients with advanced tumors, but is exceedingly hard to diagnose. Of fundamental importance in establishing which patients should undergo proactive management are selection criteria, criteria that still today rely on anatomopathological features. Further studies, above all concerning genetic data able to illustrate the changing molecular dynamics underlying malignant progression, are indispensable to integrate present knowledge [105]. In other conditions such as appendiceal tumors, most being low-grade lesions, the decision to undertake proactive management for PMP (for these patients second-look) depends on how the histopathological features of the primary lesion are interpreted. Interpretative variability can run the risk of undertreatment or overtreatment.

Compliance with Ethical Standards

Conflict of Interest All authors declare that they have no conflict of interest.

References

 Sadeghi B, Arvieux C, Glehen O, et al. (2000) Peritoneal carcinomatosis from non-gynecologic malignancies: results of the EVOCAPE 1 multicentric prospective study. Cancer 88(2):358– 363

- 2. Sugarbaker PH (1996) Peritoneal carcinomatosis: principle of management. Kluwer Academic, Boston
- 3. Sugarbaker PH (2013) Cytoreductive surgery and perioperative chemotherapy for peritoneal surface malignancy: textbook and video atlas. Cine-Med Publishing Inc.
- Chua TC, Moran BJ, Sugarbaker PH, et al. (2012) Early- and long-term outcome data of patients with pseudomyxoma peritonei from appendiceal origin treated by a strategy of cytoreductive surgery and hyperthermic intraperitoneal chemotherapy. J Clin Oncol 10;30(20):2449–2456
- Bakrin N, Bereder JM, Decullier E, et al. (2013) Peritoneal carcinomatosis treated with cytoreductive surgery and hyperthermic intraperitoneal chemotherapy (HIPEC) for advanced ovarian carcinoma: a French multicentre retrospective cohort study of 566 patients. Eur J Surg Oncol 39(12):1435–1443
- Yang XJ, Huang CQ, Suo T, et al. (2011) Cytoreductive surgery and hyperthermic intraperitoneal chemotherapy improves survival of patients with peritoneal carcinomatosis from gastric cancer: final results of a phase III randomized clinical trial. Ann Surg Oncol 18(6):1575–1581
- Elias D, Gilly F, Boutitie F, et al. (2010) Peritoneal colorectal carcinomatosis treated with surgery and perioperative intraperitoneal chemotherapy: retrospective analysis of 523 patients from a multicentric French study. J Clin Oncol 28(1):63–68
- Yan TD, Deraco M, Baratti D, et al. (2009) Cytoreductive surgery and hyperthermic intraperitoneal chemotherapy for malignant peritoneal mesothelioma: multi-institutional experience. J Clin Oncol 27(36):6237–6242
- Sugarbaker PH (2015) Prevention and management of peritoneal metastases from gastrointestinal cancer: a short history of a paradigm for peritoneal surface malignancies. In: Di Giorgio A, Pinto E, Sammartino P, Roviello F (eds) In Treatment of peritoneal surface malignancies: state of art and perspectives, Editors edn. Springer Verlag, pp. 93–105
- Yan L, Yang Y, Yang L (2014) Report of the 9th international congress on peritoneal surface malignancies. Cancer Biol Med 11(4):281–284
- Cardi M, Sammartino P, Framarino ML, et al. (2013) Treatment of peritoneal carcinomatosis from breast cancer by maximal cytoreduction and HIPEC: a preliminary report on 5 cases. Breast 22(5):845–849
- van Oudheusden TR, Lemmens VE, Braam HJ (2015) Peritoneal metastases from small bowel cancer: results of cytoreductive surgery and hyperthermic intraperitoneal chemotherapy in The Netherlands. Surgery 157(6):1023–1027
- Delotte J, Desantis M, Frigenza M, et al. (2014) Cytoreductive surgery with hyperthermic intraperitoneal chemotherapy for the treatment of endometrial cancer with peritoneal carcinomatosis. Eur J Obstet Gynecol Reprod Biol 172:111–114
- Jacquet P, Sugarbaker PH (1996) Clinical research methodologies in diagnosis and staging of patients with peritoneal carcinomatosis. Cancer Treat Res 82:359–374
- da Silva RG, Sugarbaker PH (2006) Analysis of prognostic factors in seventy patients having a complete cytoreduction plus perioperative intraperitoneal chemotherapy for carcinomatosis from colorectal cancer. J Am Coll Surg 203(6):878–886
- Elias D, Mariani A, Cloutier AS, et al. (2014) Modified selection criteria for complete cytoreductive surgery plus HIPEC based on peritoneal cancer index and small bowel involvement for peritoneal carcinomatosis of colorectal origin. Eur J Surg Oncol 40(11): 1467–1473
- 17. Goéré D, Souadka A, Faron M, et al. (2015) Extent of Colorectal Peritoneal Carcinomatosis: Attempt to Define a Threshold Above Which HIPEC Does Not Offer Survival Benefit: A Comparative Study. Ann Surg Oncol 29[Epub ahead of print]

- Canbay E, Mizumoto A, Ichinose M, et al. (2014) Outcome data of patients with peritoneal carcinomatosis from gastric origin treated by a strategy of bidirectional chemotherapy prior to cytoreductive surgery and hyperthermic intraperitoneal chemotherapy in a single specialized center in Japan. Ann Surg Oncol 21(4):1147–1152
- 19. Sugarbaker PH (2000) It's what the surgeon doesn't see that kills the patient. J Nippon Med Sch 67(1):5–8
- Misdraji J (2015) Mucinous epithelial neoplasms of the appendix and pseudomyxoma peritonei. Mod Pathol 28(Suppl 1):S67–S79
- McDonald JR, O'Dwyer ST, Rout S, et al. (2012) Classification of and cytoreductive surgery for low-grade appendiceal mucinous neoplasms. Br J Surg 99(7):987–992
- Honoré C, Caruso F, Dartigues P, et al. (2015) Strategies for preventing pseudomyxoma peritonei after resection of a mucinous neoplasm of the appendix. Anticancer Res 35(9):4943–4947
- Torre LA, Bray F, Siegel RL, et al. (2015) Global cancer statistics, 2012. CA Cancer J Clin 65(2):87–108
- D'Angelica M, Gonen M, Brennan MF, et al. (2004) Patterns of initial recurrence in completely resected gastric adenocarcinoma. Ann Surg 240(5):808–816
- Sasako M, Sano T, Yamamoto S, et al. (2008) Japan clinical oncology group. D2 lymphadenectomy alone or with para-aortic nodal dissection for gastric cancer. N Engl J Med 359(5):453–462
- Kuramoto M, Shimada S, Ikeshima S, et al. (2009) Extensive intraoperative peritoneal lavage as a standard prophylactic strategy for peritoneal recurrence in patients with gastric carcinoma. Ann Surg 250(2):242–246
- Boku N (2008) Gastrointestinal oncology study group of Japan clinical oncology group. Chemotherapy for metastatic disease: review from JCOG trials. Int J Clin Oncol 13(3):196–200
- Glehen O, Gilly FN, Arvieux C, et al. (2010) Association Française de Chirurgie. Peritoneal carcinomatosis from gastric cancer: a multi-institutional study of 159 patients treated by cytoreductive surgery combined with perioperative intraperitoneal chemotherapy. Ann Surg Oncol 17(9):2370–2377
- Magge D, Zenati M, Mavanur A, et al. (2014) Aggressive locoregional surgical therapy for gastric peritoneal carcinomatosis. Ann Surg Oncol 21(5):1448–1455
- Badgwell B, Cormier JN, Krishnan S, et al. (2008) Does neoadjuvant treatment for gastric cancer patients with positive peritoneal cytology at staging laparoscopy improve survival? Ann Surg Oncol 15(10):2684–2691
- Lorenzen S, Panzram B, Rosenberg R, et al. (2010) Prognostic significance of free peritoneal tumor cells in the peritoneal cavity before and after neoadjuvant chemotherapy in patients with gastric carcinoma undergoing potentially curative resection. Ann Surg Oncol 17(10):2733–2739
- Leake PA, Cardoso R, Seevaratnam R, et al. (2011) A systematic review of the accuracy and utility of peritoneal cytology in patients with gastric cancer. Gastric Cancer 15(Suppl 1):S27–S37
- Huang JY, Xu YY, Sun Z, et al. (2012) Comparison different methods of intraoperative and intraperitoneal chemotherapy for patients with gastric cancer: a meta-analysis. Asian Pac J Cancer Prev 13(9):4379–4385
- Sun J, Song Y, Wang Z, et al. (2012) Benefits of hyperthermic intraperitoneal chemotherapy for patients with serosal invasion in gastric cancer: a meta-analysis of the randomized controlled trials. BMC Cancer 12:526
- 35. Mi DH, Li Z, Yang KH, et al. (2013) Surgery combined with intraoperative hyperthermic intraperitoneal chemotherapy (IHIC) for gastric cancer: a systematic review and meta-analysis of randomised controlled trials. Int J Hyperth 29(2):156–167
- Jemal A, Bray F, Mm C, et al. (2011) Global cancer statistics. CA Cancer J Clin 61(2):69–90

- 37. http://www.cancer.gov/cancertopics/pdq/treatment/colon/ HealthProfessional
- Pugh SA, Shinkins B, Fuller A et al (2015) Site and Stage of Colorectal Cancer Influence the Likelihood and Distribution of Disease Recurrence and Postrecurrence Survival: Data From the FACS Randomized Controlled Trial. Ann Surg. [Epub ahead of print].
- Augestad KM, Bakaki PM, Rose J, et al. (2015) Metastatic spread pattern after curative colorectal cancer surgery. A retrospective, longitudinal analysis. Cancer Epidemiol 39(5):734–744
- Gall FP, Hermanek P (1992) Change and current status of surgical treatment of colorectal cancer. Report of experiences of the Erlangen Surgical University Clinic. Chirurg 63(4):227–234
- West NP, Sutton KM, Ingeholm P, et al. (2010) Improving the quality of colon cancer surgery through a surgical education program. Dis Colon Rectum 53(12):1594–1603
- Heald RJ, Ryall RD (1986) Recurrence and survival after total mesorectal excision for rectal cancer. Lancet 1(8496):1479–1482
- Martling AL, Holm T, Rutqvist LE, et al. (2000) Effect of a surgical training programme on outcome of rectal cancer in the county of Stockholm. Stockholm colorectal cancer study group, Basingstoke bowel cancer research project. Lancet 356(9224): 93–96
- 44. Kapiteijn E, Putter H, van de Velde CJ (2002) Cooperative investigators of the Dutch ColoRectal cancer group. Impact of the introduction and training of total mesorectal excision on recurrence and survival in rectal cancer in The Netherlands. Br J Surg 89(9): 1142–1149
- 45. Wibe A, Møller B, Norstein J, et al. (2002) Norwegian rectal cancer group. A national strategic change in treatment policy for rectal cancer–implementation of total mesorectal excision as routine treatment in Norway. A national audit. Dis Colon Rectum 45(7):857–866
- Birgisson H, Talbäck M, Gunnarsson U, et al. (2005) Improved survival in cancer of the colon and rectum in Sweden. Eur J Surg Oncol 31(8):845–853
- Iversen LH, Nørgaard M, Jepsen P, et al. (2007) Northern Danish cancer quality assessment group. Trends in colorectal cancer survival in northern Denmark: 1985-2004. Color Dis 9(3):210–217
- Talbäck M, Stenbeck M, Rosén M, et al. (2003) Cancer survival in Sweden 1960-1998–developments across four decades. Acta Oncol 42(7):637–659
- Lemmens V, van Steenbergen L, Janssen-Heijnen M, et al. (2010) Trends in colorectal cancer in the south of The Netherlands 1975-2007: rectal cancer survival levels with colon cancer survival. Acta Oncol 49(6):784–796
- Siegel R, Ma J, Zou Z, et al. (2014) Cancer statistics, 2014. CA Cancer J Clin 64(1):9–29
- Joern F, Gunter H, Thomas J, et al. (2015) Outcome for stage II and III rectal and colon cancer equally good after treatment improvement over three decades. Int J Color Dis 30(6):797–806
- Harji DP, Sagar PM, Boyle K, et al. (2013) Surgical resection of recurrent colonic cancer. Br J Surg 100(7):950–958
- Yun JA, Yun SH, Park YA et al (2015) Oncologic Outcomes of Single-incision Laparoscopic Surgery Compared With Conventional Laparoscopy for Colon Cancer. Ann Surg. [Epub ahead of print]
- Manfredi S, Bouvier AM, Lepage C, et al. (2006) Incidence and patterns of recurrence after resection for cure of colonic cancer in a well Defined population. Br J Surg 93(9):1115–1122
- Sjövall A, Granath F, Cedermark B, et al. (2007) Loco-regional recurrence from colon cancer: a population-based study. Ann Surg Oncol 14(2):432–440
- Colon Cancer Laparoscopic or Open Resection Study Group (2009) Survival after laparoscopic surgery versus open surgery

for colon cancer: long-term outcome of a randomised clinical trial. Lancet Oncol 10(1):44–52

- Elferink MA, Visser O, Wiggers T, et al. (2012) Prognostic factors for locoregional recurrences in colon cancer. Ann Surg Oncol 19(7):2203–2211
- Green BL, Marshall HC, Collinson F, et al. (2013) Long-term follow-up of the medical research council CLASICC trial of conventional versus laparoscopically assisted resection in colorectal cancer. Br J Surg 100(1):75–82
- Cortet M, Grimault A, Cheynel N, et al. (2013) Patterns of recurrence of obstructing colon cancers after surgery for cure: a population-based study. Color Dis 15(9):1100–1106
- 60. Kornmann M, Staib L, Wiegel T, et al. (2013) Long-term results of 2 adjuvant trials reveal differences in chemosensitivity and the pattern of metastases between colon cancer and rectal cancer. Clin Colorectal Cancer 12(1):54–61
- Krarup PM, Nordholm-Carstensen A, Jorgensen LN, et al. (2014) Anastomotic leak increases distant recurrence and long-term mortality after curative resection for colonic cancer: a nationwide cohort study. Ann Surg 259(5):930–938
- Park JH, Kim MJ, Park SC, et al. (2015) Difference in time to locoregional recurrence between patients with right-sided and leftsided colon cancers. Dis Colon Rectum 58(9):831–837
- Watanabe T, Itabashi M, Shimada Y, et al. (2015) Japanese society for cancer of the colon and rectum. Japanese society for cancer of the colon and rectum (JSCCR) guidelines 2014 for treatment of colorectal cancer. Int J Clin Oncol 20(2):207–239
- van Gestel YR, Thomassen I, Lemmens VE, et al. (2014) Metachronous peritoneal carcinomatosis after curative treatment of colorectal cancer. Eur J Surg Oncol 40(8):963–969
- 65. Kerscher AG, Chua TC, Gasser M, et al. (2013) Impact of peritoneal carcinomatosis in the disease history of colorectal cancer management: a longitudinal experience of 2406 patients over two decades. Br J Cancer 108(7):1432–1439
- Segelman J, Granath F, Holm T, et al. (2012) Incidence, prevalence and risk factors for peritoneal carcinomatosis from colorectal cancer. Br J Surg 99(5):699–705
- Chang GJ, Kaiser AM, Mills S, et al. (2012) Standards practice task force of the American society of colon and rectal surgeons. Practice parameters for the management of colon cancer. Dis Colon Rectum 55(8):831–843
- Bowne WB, Lee B, Wong WD, et al. (2005) Operative salvage for locoregional recurrent colon cancer after curative resection: an analysis of 100 cases. Dis Colon Rectum 48(5):897–909
- Esquivel J, Elias D, Baratti D, et al. (2008) Consensus statement on the loco regional treatment of colorectal cancer with peritoneal dissemination. J Surg Oncol 98(4):263–267
- Chua TC, Morris DL, Esquivel J (2010) Impact of the peritoneal surface disease severity score on survival in patients with colorectal cancer peritoneal carcinomatosis undergoing complete cytoreduction and hyperthermic intraperitoneal chemotherapy. Ann Surg Oncol 17(5):1330–1336
- Maggiori L, Elias D (2010) Curative treatment of colorectal peritoneal carcinomatosis: current status and future trends. Eur J Surg Oncol 36(7):599–603
- Cashin PH, Dranichnikov F, Mahteme H (2014) Cytoreductive surgery and hyperthermic intra-peritoneal chemotherapy treatment of colorectal peritoneal metastases: cohort analysis of high volume disease and cure rate. J Surg Oncol 110(2):203–206
- 73. Goéré D, Malka D, Tzanis D, et al. (2013) Is there a possibility of a cure in patients with colorectal peritoneal carcinomatosis amenable to complete cytoreductive surgery and intraperitoneal chemotherapy? Ann Surg 257(6):1065–1071
- Jayne DG, Fook S, Loi C, et al. (2002) Peritoneal carcinomatosis from colorectal cancer. Br J Surg 89(12):1545–1550

- Hompes D, Tiek J, Wolthuis A, et al. (2012) HIPEC in T4a colon cancer: a defendable treatment to improve oncologic outcome? Ann Oncol 23(12):3123–3129
- Noura S, Ohue M, Shingai T, et al. (2011) Effects of intraperitoneal chemotherapy with mitomycin C on the prevention of peritoneal recurrence in colorectal cancer patients with positive peritoneal lavage cytology findings. Ann Surg Oncol 18(2):396–404
- Sloothaak DA, Mirck B, Punt CJ, et al. (2014) Intraperitoneal chemotherapy as adjuvant treatment to prevent peritoneal carcinomatosis of colorectal cancer origin: a systematic review. Br J Cancer 111(6):1112–1121
- Elias D, Honoré C, Dumont F, et al. (2011) Results of systematic second-look surgery plus HIPEC in asymptomatic patients presenting a high risk of developing colorectal peritoneal carcinomatosis. Ann Surg 254(2):289–293
- Sammartino P, Sibio S, Accarpio F, et al. (2014) Prevention of peritoneal carcinomatosis from colorectal cancer: a critical issue. Ann Surg 259(3):e51
- Klaver CE, Musters GD, Bemelman WA, et al. (2015) Adjuvant hyperthermic intraperitoneal chemotherapy (HIPEC) in patients with colon cancer at high risk of peritoneal carcinomatosis; the COLOPEC randomized multicentre trial. BMC Cancer 15:428
- Smith NJ, Bees N, Barbachano Y, et al. (2007) Preoperative computed tomography staging of nonmetastatic colon cancer predicts outcome: implications for clinical trials. Br J Cancer 96(7):1030– 1036
- Dighe S, Blake H, Koh MD, Swift I, et al. (2010) Accuracy of multidetector computed tomography in identifying poor prognostic factors in colonic cancer. Br J Surg 97(9):1407–1415
- Sibileau E, Ridereau-Zins C, Vanel D, et al. (2014) Accuracy of water-enema multidetector computed tomography (WE-MDCT) in colon cancer staging: a prospective study. Abdom Imaging 39(5):941–948
- Wiegering A, Kunz M, Hussein M, et al. (2015) Diagnostic value of preoperative CT scan to stratify colon cancer for neoadjuvant therapy. Int J Color Dis 30(8):1067–1073
- Stewart CJ, Hillery S, Platell C, et al. (2011) Assessment of serosal invasion and criteria for the classification of pathological (p) T4 staging in colorectal carcinoma: confusions, controversies and criticisms. Cancers (Basel) 3(1):164–181
- Gallagher B, Urbanski SJ. The significance of pleural elastica invasion by lung carcinomas. Hum Pathol;21(5):512–517.
- Shinto E, Ueno H, Hashiguchi Y et al (2004) The subserosal elastic lamina: an anatomic landmark for stratifying pT3 colorectal cancer. Dis Colon Rectum;47(4):467–473.
- Kojima M, Nakajima K, Ishii G, et al. (2010) Peritoneal elastic laminal invasion of colorectal cancer: the diagnostic utility and clinicopathologic relationship. Am J Surg Pathol 34(9):1351– 1360
- Liang WY, Chang WC, Hsu CY, et al. (2013) Retrospective evaluation of elastic stain in the assessment of serosal invasion of pT3N0 colorectal cancers. Am J Surg Pathol 37(10):1565–1570
- Yokota M, Kojima M, Nomura S, et al. (2014) Clinical impact of elastic laminal invasion in colon cancer: elastic laminal invasion-

positive stage II colon cancer is a high-risk equivalent to stage III. Dis Colon Rectum 57(7):830–838

- 91. Foxtrot Collaborative Group (2012) Feasibility of preoperative chemotherapy for locally advanced, operable colon cancer: the pilot phase of a randomised controlled trial. Lancet Oncol 13(11):1152–1160
- 92. Sammartino P, Sibio S, Biacchi D, et al. (2012) Prevention of peritoneal metastases from colon cancer in high-risk patients: preliminary results of surgery plus prophylactic HIPEC. Gastroenterol Res Pract 2012:141585
- Sammartino P, Sibio S, Biacchi D, et al. (2014) Long-term results after proactive management for locoregional control in patients with colonic cancer at high risk of peritoneal metastases. Int J Color Dis 29(9):1081–1089
- Elias D, Lefevre JH, Chevalier J, et al. (2009) Complete cytoreductive surgery plus intraperitoneal chemohyperthermia with oxaliplatin for peritoneal carcinomatosis of colorectal origin. J Clin Oncol 27(5):681–685
- Ledermann JA, Raja FA, Fotopoulou C, et al. (2013) ESMO Guidelines Working Group. Newly diagnosed and relapsed epithelial ovarian carcinoma: ESMO Clinical Practice Guidelines for diagnosis, treatment and follow-up. Ann Oncol 24(Suppl 6):vi24– vi32
- Nelson H, Petrelli N, Carlin A, et al. (2001) National cancer institute expert panel. Guidelines 2000 for colon and rectal cancer surgery. J Natl Cancer Inst 93(8):583–596
- 97. AJCC Cancer Staging Manual 7th Edition (2010) American joint committee on cancer. Springer, New York
- Smeenk RM, van Velthuysen ML, Verwaal VJ, et al. (2008) Appendiceal neoplasms and pseudomyxoma peritonei: a population based study. Eur J Surg Oncol 34(2):196–201
- 99. Amini A, Masoumi-Moghaddam S, Ehteda A, et al. (2014) Secreted mucins in pseudomyxoma peritonei: pathophysiological significance and potential therapeutic prospects. Orphanet J Rare Dis 9:71
- Jemal A, Siegel R, Ward E, et al. (2009) Cancer statistics, 2009. CA Cancer J Clin 59(4):225–249
- 101. Pai RK, Beck AH, Norton JA, et al. (2009) Appendiceal mucinous neoplasms: clinicopathologic study of 116 cases with analysis of factors predicting recurrence. Am J Surg Pathol 33(10):1425– 1439
- Shaib WL, Goodman M, Chen Z et al (2015) Incidence and survival of appendiceal mucinous neoplasms: a SEER analysis. Am J Clin Oncol [Epub Ahead of Print]
- Wright GP, Mater ME, Carroll JT, et al. (2015) Is there truly an oncologic indication for interval appendectomy? Am J Surg 209(3):442–446
- 104. Fish R, Selvasekar C, Crichton P, et al. (2014) Risk-reducing laparoscopic cytoreductive surgery and hyperthermic intraperitoneal chemotherapy for low-grade appendiceal mucinous neoplasm: early outcomes and technique. Surg Endosc 28(1):341–345
- Lenz HJ, Stintzing S (2014) So much effort, so little progress? J Natl Cancer Inst 106(10)